IOP Conf. Series: Materials Science and Engineering 135 (2016) 012054 doi:10.1088/1757-899X/135/1/012054

Experimental study of radiopharmaceuticals based on technetium-99m labeled derivative of glucose for tumor diagnosis

R. Zeltchan^{1, 2}, A. Medvedeva^{1,2}, I. Sinilkin^{1,2}, O. Bragina², V. Chernov^{1,2}, E. Stasyuk², A. Rogov², E. Il'ina², L. Larionova², V. Skuridin², A. Dergilev³.

1 Tomsk Cancer Research Institute, Tomsk, Kooperativny Street, 5, Tomsk, Russia 2 Tomsk Polytechnic University, Tomsk, Lenin Avenue, 30, Tomsk, Russia 3Novosibirsk State Medical University, Krasny Prospect, 52, Novosibirsk, Russia

E-mail: r.zelchan@yandex.ru

Abstract. Purpose: to study the potential utility of 1-thio-D-glucose labeled with 99mTc for cancer imaging in laboratory animals. Materials and method: the study was carried out in cell cultures of normal CHO (Chinese hamster ovary cells CHO) and malignant tissues MCF-7 (human breast adenocarcinoma MCF-7). To evaluate the uptake of 99mTc-1-thio-D-glucose in normal and tumor tissue cells, 25 MBq of 1-thio-D-glucose labeled with 99mTc was added to the vials with 3 million cells and incubated for 30 minutes at room temperature. After centrifugation of the vials with cells, the supernatant was removed. Radioactivity in vials with normal and tumor cells was then measured. In addition, the study included 40 mice of C57B1/6j lines with tumor lesion of the right femur. For neoplastic lesions, Lewis lung carcinoma model was used. Following anesthesia, mice were injected intravenously with 25MBq of 99mTc-1-thio-D-glucose. Planar scintigraphy was performed 15 minutes later in a matrix of 512x512 pixels for 5 minutes. Results: when measuring the radioactivity of normal and malignant cells after incubation with 99mTc-1-thio-Dglucose, it was found that the radioactivity of malignant cells was higher than that of normal cells. The mean values of radioactivity levels in normal and malignant cells were 0.3±0.15MBq and 1.07±0.6MBq, respectively. All examined animals had increased accumulation of 99mTc-1-thio-D-glucose at the tumor site. The accumulation of 99mTc-1-thio-D-glucose in the tumor was on average twice as high as compared to the symmetric region. Conclusion: The present study demonstrated that 99mTc-1-thio-D-glucose is a prospective radiopharmaceutical for cancer visualization. In addition, high accumulation of 99mTc-1-thio-D-glucose in the culture of cancer cells and in tumor tissue of animals demonstrates tumor tropism of the radiopharmaceutical.

1. Introduction

Nuclear medicine techniques have become an indispensable tool for the diagnosis, treatment planning and management of cancer patients [[1], [2]]. Currently, there is a continuous search for new, more specific and efficient diagnostic and therapeutic radiopharmaceuticals. At the same time, the development of nuclear medicine imaging technologies in Russia is still far behind the world level. It is estimated that the demand for radiopharmaceuticals in Russia is satisfied by no more than 1-3%. A variety of positron-emitting nuclides is currently utilized to detect tumors and metastases as well as to monitor treatment response. The most commonly used PET radiopharmaceutical is a derivative of glucose, namely 2-(18F) fluoro-2-deoxy-glucose (18F-FDG) [[3]]. Despite the high diagnostic value of 18F-FDG-PET, the widespread use of this imaging modality in Russia is limited because of its high cost and lack of PET centers. In spite of advances in PET technologies worldwide, a large number of nuclear medicine laboratories in Russia are still equipped with gamma cameras. There are more than 200 SPECT (single photon emission computed tomography) centers in Russia. The most frequently used radionuclide for SPECT is technetium-99m, therefore, it seems relevant to develop innovative radiopharmaceuticals for molecular imaging based on technetium-99m-labeled glucose derivatives [[4], [5], [6],]. The main

IOP Conf. Series: Materials Science and Engineering 135 (2016) 012054 doi:10.1088/1757-899X/135/1/012054

advantage of radiotracers based on technetium-99m-labeled glucose derivatives is the ability to image different tumor types using a gamma camera, thus significantly reducing the cost of the diagnostic procedure. A new tumor seeking agent, 99mTc-labeled 1-thio-D-glucose, is one of these radiotracers (Figure.1). It was developed at the Polytechnic University and Cancer Research Institute (Tomsk, Russia). It is currently under preclinical safety testing at the Tomsk Cancer Research Institute. Thus, the purpose of the present study was to evaluate the potential utility of 99mTc-1-thio-D-glucose for tumor tissue imaging in animals.

2. Materials and methods

The radiopharmaceutical (99mTc-1-thio-D-glucose) was prepared from the reagent (lyophilizate) by adding 4 ml of sodium pertechnetate (99mTc). The composition of reagent (lyophilizate) was a solution of 1-thio-D-glucose in the presence of tin (II) chloride dihydrate (SnCl₂ · 2 H₂O). After adding the reagent into a sterile vial, 99mTc sodium pertechnetate solution was incubated for 30 minutes at room temperature. The finished solution was a clear, colorless liquid. Description of the radiopharmaceutical: clear liquid, pH from 4.0 to 8.0 (6 \pm 2); radiochemical impurity was not more than 8%. Radionuclide impurities: 99Mo - no more than $2 \cdot 10^{-3}$ %, others - no more than $1 \cdot 10$ -4%. The concentration of sodium chloride ranged from 8.0 to 10.0 mg/ml. The content of the derivative of 1-thio-D-glucose was not more than 0.625 mg / ml. The content of tin dichloride dehydrate was 0.044-0,052 mg / ml. Gamma spectrum 99mTc 1-thio-D-glucose had a characteristic line with the energy of 0.140 MeV.

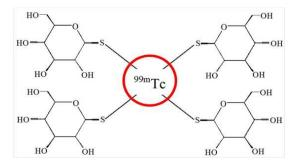

Figure 1. Chemical structure of 99mTc-1-thio-D-glucose.

The potential utility of 99mTc-1-thio-D-glucose for tumor imaging was studied in vitro and in vivo models. In vitro studies, cell cultures from normal (Chinese hamster ovary (CHO) cells) and cancer tissues (MCF 7–human breast adenocarcinoma cell line) were used. To evaluate the uptake of 99mTc-1-thio-D-glucose in normal and tumor tissue cells, 25 MBq in 200 μ L of technetium-99m-labeled glucose derivative was added to vials with 3,000,000 cells/ml, 5 vials for each cell culture. The vials with cells were then incubated for 30 minutes at room temperature with periodic gentle shaking to avoid cell adhesion. After completion of incubation, vials were centrifuged at 300 rpm for 5 minutes. After sedimentation, the supernatant was removed carefully and the radioactivity measurement of the sediment and supernatant was made. Thereafter, cells were washed three times by adding 1 ml of buffer to each vial and centrifugation vials. PBS + 1% BCA were used as a buffer.

Radioactivity in the sediment and supernatant was measured after each washing. After the final cell washing, cell-labeling efficiency, a percentage of 99mTc-labeled 1-thio-D-glucose accumulation in normal and cancer tissue cells, was measured. In addition, planar scintigraphic imaging of the culture plates with vials was performed.

In vivo studies, the potential utility of 99mTc-labeled 1-thio-D-glucose for tumor visualization was studied using the intramuscularly implanted solid Lewis lung carcinoma model in C57BL/6J mice (Bank of Cell Lines, NN Blokhin Russian Cancer Research Center, Moscow). A total of 40 male and female mice, weighing 30±5g and 12 weeks of age, were used. The tumor size was 2± 0.2cm³. The acquisition, care and housing of laboratory animals were in compliance with federal and local laws and regulations, as well as with ethical and legal principles of the European Convention for the Protection of Vertebrate Animals (Strasbourg, 1986). Mice were anesthetized by inhalation of ethyl ether. To study the 99mTc-labeled 1-thio-D-glucose accumulation in the body of C57BL/6J mice bearing Lewis lung carcinoma, the radiotracer was injected intravenously in diagnostic dose after anesthesia. Whole-body gamma scintigraphy using SiemensE.Cam 180 gamma camera was performed 10-15 min after intravenous

PowerPlants2016 IOP Publishing

IOP Conf. Series: Materials Science and Engineering 135 (2016) 012054 doi:10.1088/1757-899X/135/1/012054

injection of the radiotracer. We used the high-resolution, low-energy collimators for 140keV energy. The mice were placed with their ventral surface to the gamma camera detector so that the imaging field of view could encompass the whole body of the animal. Each image was acquired for 5 minutes. About 500,000 counts were recorded in each image with matrix size of 256x256 pixels. Radioactivity in regions of interest drawn in various organs of the mice and in tumor tissue was measured. Statistical analysis was performed using E.soft Software Version 5.5 (Siemens).

3. Results

The radioactivity in normal and tumor tissue cells after the final washing was measured using a gamma counter. The mean radioactivity levels in normal and tumor tissue cells after the final washing were 0.3±0.15 MBq and 1.07±0.6 MBq, respectively. Thus, the 99mTc-labeled 1-thio-D-glucos uptake in cancer cells (MCF 7) was 3.5 times higher than that in normal tissue cells (CHO). Planar scintigraphic images of plates with culture vials showed more intense radiotracer accumulation in cancer tissue cells (Figure. 2).



Figure 2. Scintigraphic imaging of culture plates containing cancer cells (1) and normal tissue cells (2) after incubation with 99mTc-labeled 1-thio-D-glucos and 3-time washing.

Planar scintigraphy was performed on tumor-bearing mice 10-15 minutes after intravenous injection of 25 MBq of 99mTc-labeled 1-thio-D-glucos. Tumor was visualized in all mice. Most scintigraphic images demonstrated the tumor as a site of extremely high radiotracer uptake with clear contours. The uptake of the radiotracer in the tumor was frequently heterogeneous, with different intensity (Figure 3).

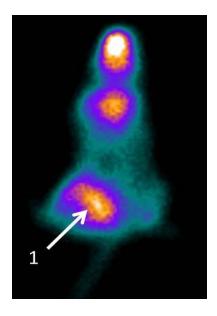

Figure 3. Scintigraphic image of tumorbearing mice at 15 minutes after intravenous injection of 99mTc-labeled 1-thio-D-glucos. There is an extremely high radiotracer uptake in the tumor of the right femur (1).

Changes in 99mTc-labeled 1-thio-D-glucos accumulation in the tumor after intravenous injection is demonstrated in Figure 4. It should be noted that the maximum concentration of the 99mTc-labeled 1-thio-D-glucos in the tumor is recorded through 2 hours following intravenous administration.

IOP Conf. Series: Materials Science and Engineering 135 (2016) 012054 doi:10.1088/1757-899X/135/1/012054

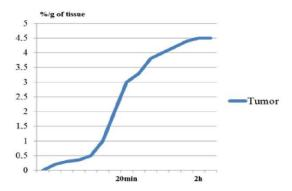

Figure 4. The dynamics of 99mTc-labeled 1-thio-D-glucos accumulation in tumors in mice after intravenous administration. The maximum concentration of the 99mTc-labeled 1-thio-D-glucos in the tumor is recorded through 2 hours following intravenous injection.

The images obtained showed that the mean radiotracer uptake intensity in the tumor was 2665.8±431 counts, while in the symmetrical tissue it was 878.3±134 counts. The relative 99mTc-labeled 1-thio-D-glucos uptake in the tumor was higher by 308.9±94% than that in the symmetrical tissue. The percentage of the radiotracer tumor uptake from the total injected radiotracer dose was calculated. At 10-15 minutes after intravenous injection, the percentage of 99mTc-labeled 1-thio-D-glucos uptake in the tumor appeared to be 8.14% of the total injected radiotracer dose. Thus, the use of 99mTc-labeled 1-thio-D-glucos radiotracer for tumor imaging by single photon emission scintigraphy allowed tumor imaging in 100% of the laboratory mice.

4. Conclusion. The results from this study indicate that 99mTc-labeled 1-thio-D-glucos, a new tumor-seeking agent based on technetium-99m-labeled glucose derivative, is a potentially useful tracer for tumor tissue imaging in the laboratory animals. Moreover, in vitro studies demonstrate highly selective accumulation of this radiotracer. The 99mTc-labeled 1-thio-D-glucos uptake in tumor tissue cells was 3 times higher than that in normal tissue cells. However, further pre-clinical studies of 99mTc-labeled 1-thio-D-glucos are necessary to investigate its pharmacokinetics and safety.

References

- [1] Chernov V I, Medvedeva A A, Sinilkin I G, Zeltchan R V, Bragina O D, Skuridin V S 2015 Siberian Journal of Oncology. 2 45-47
- [2] Van Noorden R 2013 Nature **504** 202-4
- [3] Jacobson M S, Hung J C, Mays T L, Mullan B P 2002 Mol. Imaging Biol. 4 119-127
- [4] Welling M M, Alberto R 2010 Nucl. Med. Commun. 31 239-248
- [5] Cheng D, Rusckowski M, Wang Y, Liu Y, Liu G, Liu X, Hnatowich D 2011 Curr. Radiopharm. 45-9
- [6] Chen Y, Huang Z W, He L, Zheng S L 2006 Appl. Radiat. and Isot. 64 342-347